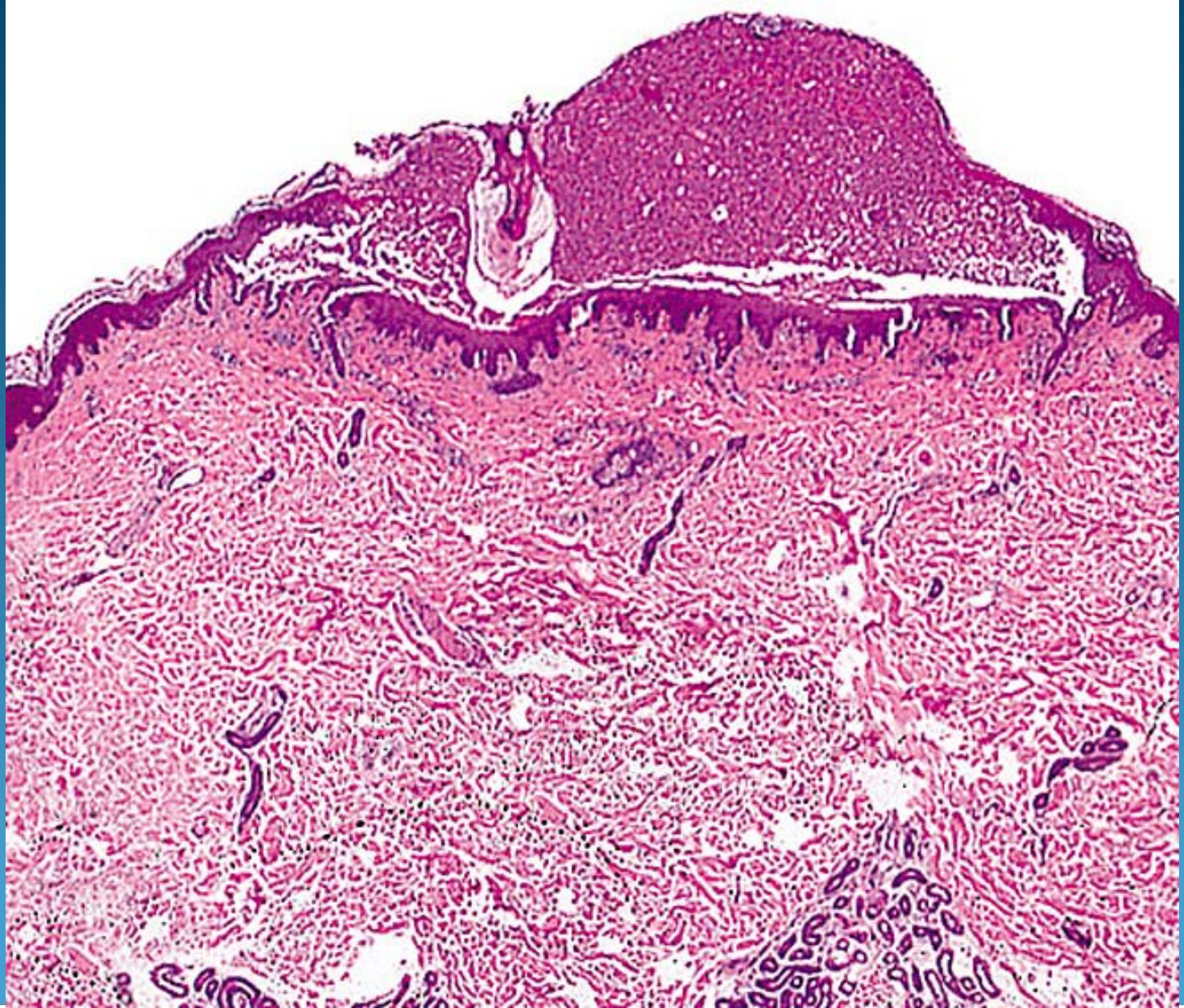
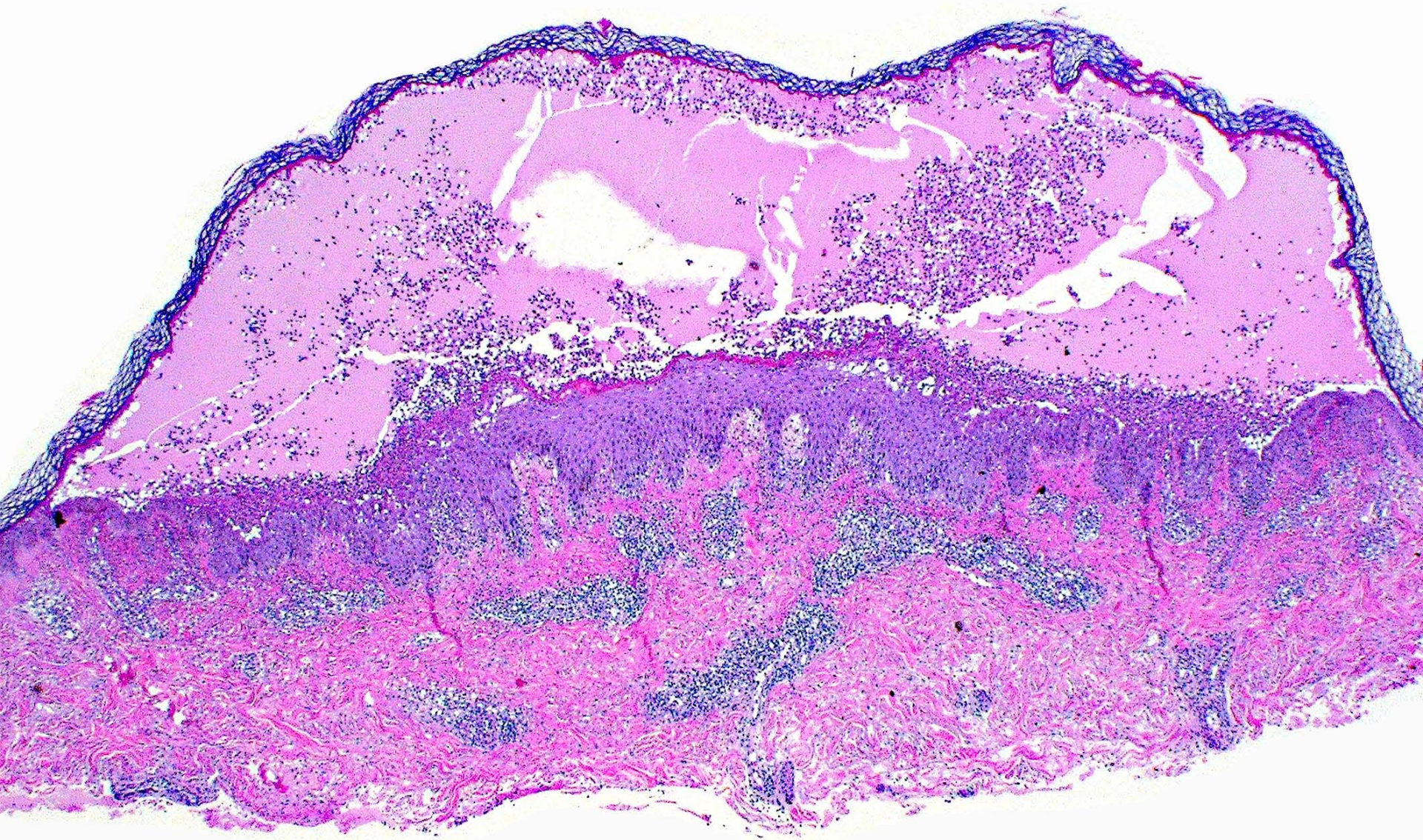
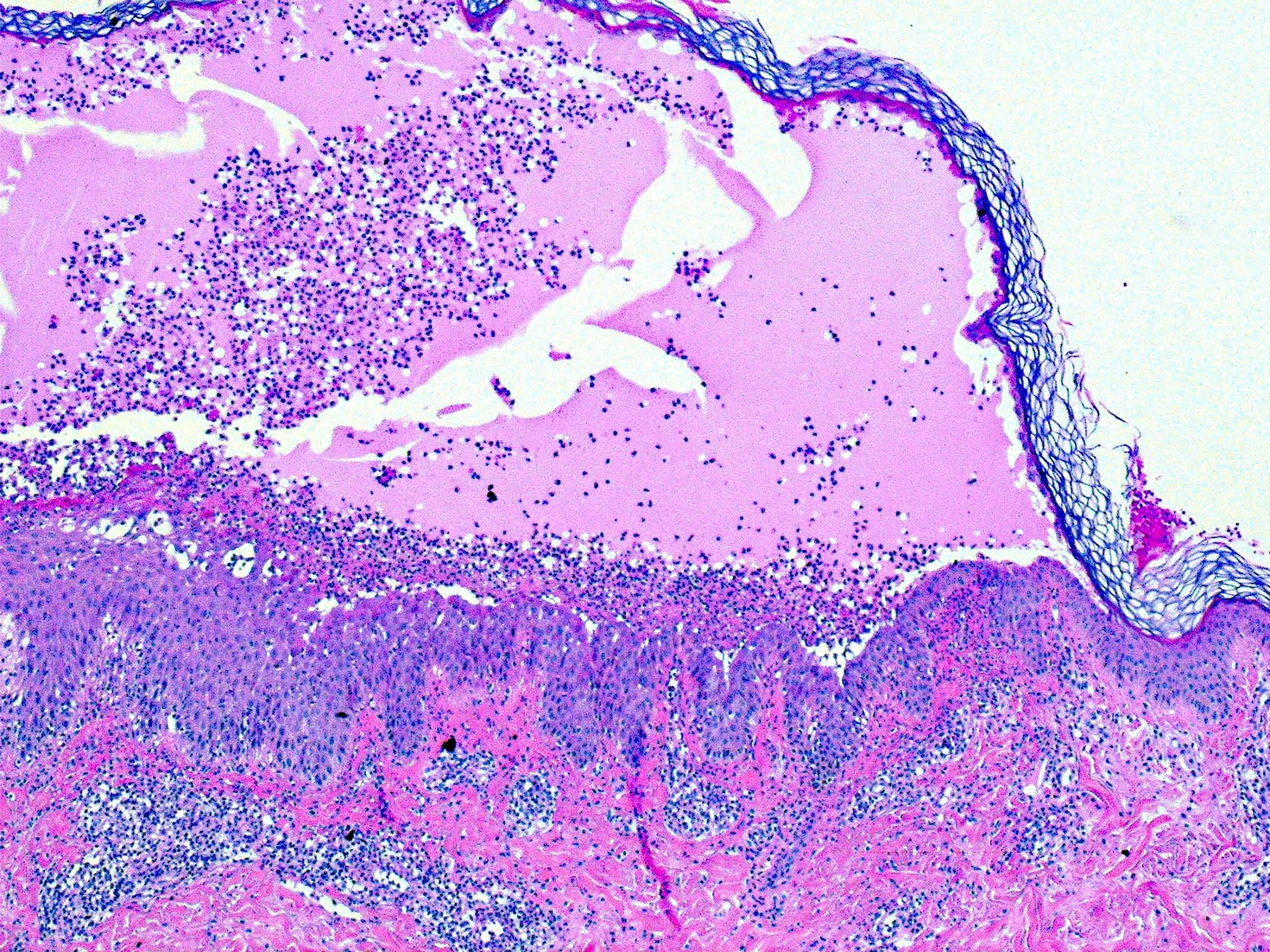
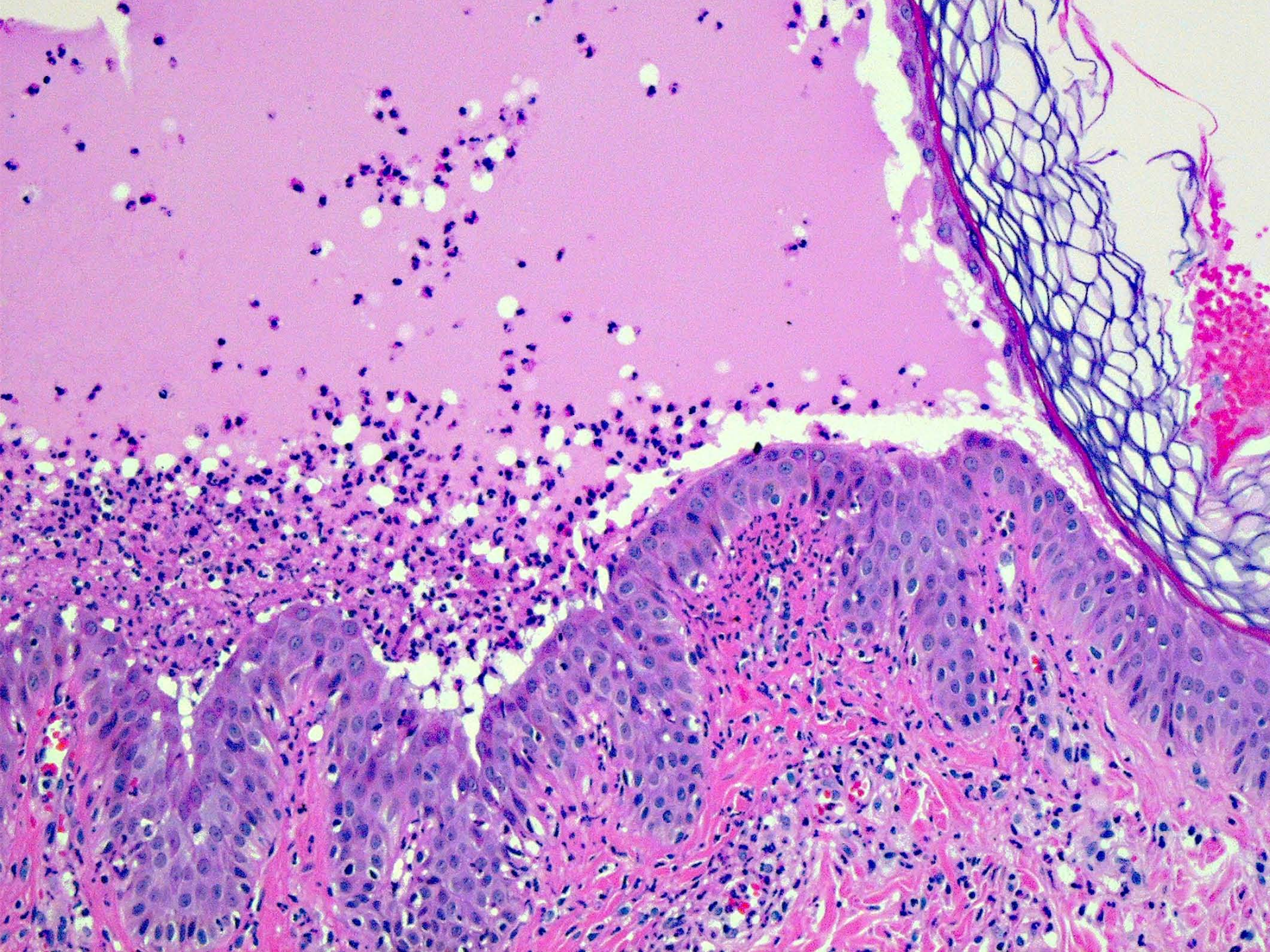




Impetigo

Pearls



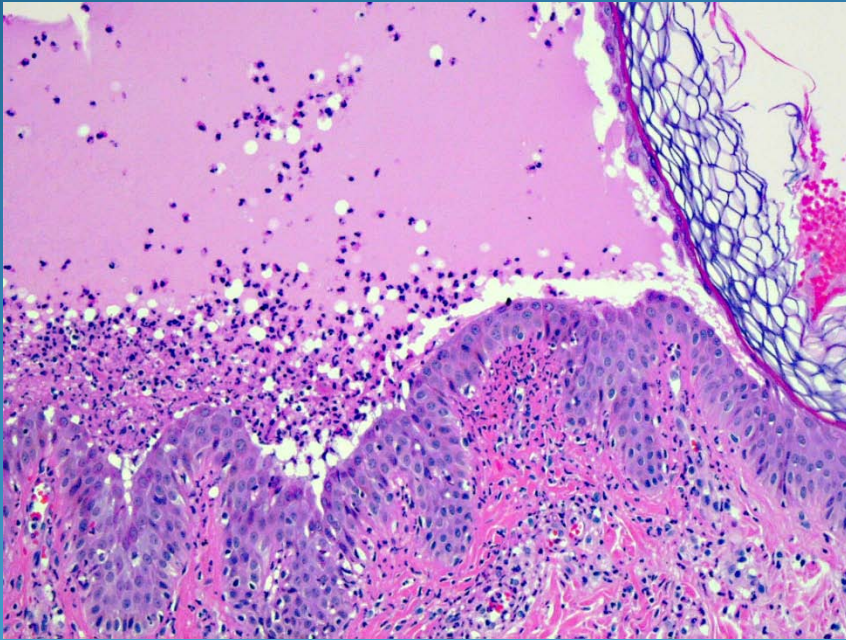

- Sub- and intra-corneal pustule with neutrophils
- No acantholysis